



A Rare Case of Tracheobronchial Anomaly: Tracheal Bronchus

Cihan Bedel¹, Sefa Türkoğlu²

1- Department of Emergency Medicine, University of Health Sciences, Antalya Training and Research Hospital, Antalya, Turkey

2- Denizli State Hospital, Department of Radiology, Denizli, Turkey

Received: 26 April 2018

Revised: 20 May 2018

Accepted: 2 June 2018

ARTICLE INFO

Corresponding author:
Cihan Bedel

Email:
cihanbedel@hotmail.com

Keywords:
Tracheal Bronchus;
Hemoptysis; Trachea

ABSTRACT

Tracheal bronchus is a rare congenital bronchial anomaly with a prevalence of 0.1-5.0%. The anomaly is generally asymptomatic in adults and detected incidentally bronchoscopy or radiologic examinations. Herein we report a case of tracheal bronchus in an adult male presenting with recurrent haemoptysis and cough.

Citation: Bedel C, Türkoğlu S. **A Rare Case of Tracheobronchial Anomaly: Tracheal Bronchus.** Case Rep Clin Pract 2018; 3(1): 63-64.

Introduction

A 67-year-old man presented with a four episodes of scanty hemoptysis and cough within ten days. He reported a similar episode of non-massive hemoptysis the previous year. He had not suffered from pulmonary tuberculosis or any allergic disorders in the past physical examination and laboratory values were unremarkable. A chest radiograph was normal. A computed tomography scan of the chest in axial and coronal view showed an abnormal bronchial structure (arrow) arising from the main bronchus above the carina (Figure 1 a-b). He was treated with a course of oral amoxicillin-clavulanic acid preparation. The patient improved symptomatically and further hemoptysis was not reported until the last

contact a month ago.

The tracheal bronchus which was first described by Sandisfort in 1785, is an aberrant bronchus that arises most often from the right tracheal wall above the carina and supplies the right upper lobe (1). The prevalence ranges from 0.1 to 5.0%. The tracheal bronchus are generally asymptomatic and they are detected only incidentally during bronchoscopy or radiologic examinations (2). Most patients with tracheal bronchus can be treated conservatively. In the case of recurrent pneumonia which is complicated by bronchiectasis surgical resection of the aberrant bronchus as well as the lobe it supplies is the treatment of choice (3).

Figure 1a

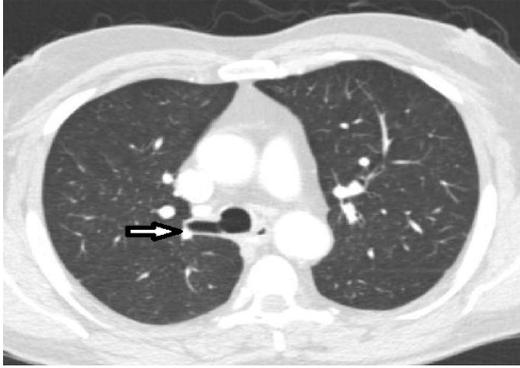

Figure 1b

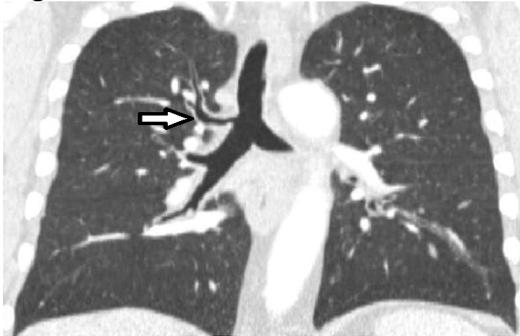

Figure 1 a-b. A computed tomography scan show an abnormal bronchial structure (arrow) arising from the main bronchus above the carina (a: axial view; b: coronal view)

Conflict of Interest

No conflict of interest was declared by the authors.

References

1. Berrocal T, Madrid C, Novo S, Gutiérrez J, Arjonilla A, Gómez-León N. Congenital anomalies of the tracheobronchial tree, lung, and mediastinum: embryology, radiology, and pathology. *Radiographics*. 2004;24(1):17.
2. Thilagavathy G, Srinivasan R, Aruna S, Bonny J, Siddhuraj C. A Rare Case of a Tracheal Bronchus. *J Clin Diagn Res*. 2012;6(6):1056-1058.
3. Kim J, Park C, Kim H, Lee KS. Surgical resection of lung cancer originating in a tracheal bronchus. *Ann Thorac Surg*. 1998;66:944-6.